KRİTİK ORGANLARI KONTURLAMANIN ÖNEMİ

RT Gökhan
ÖZUYNUK



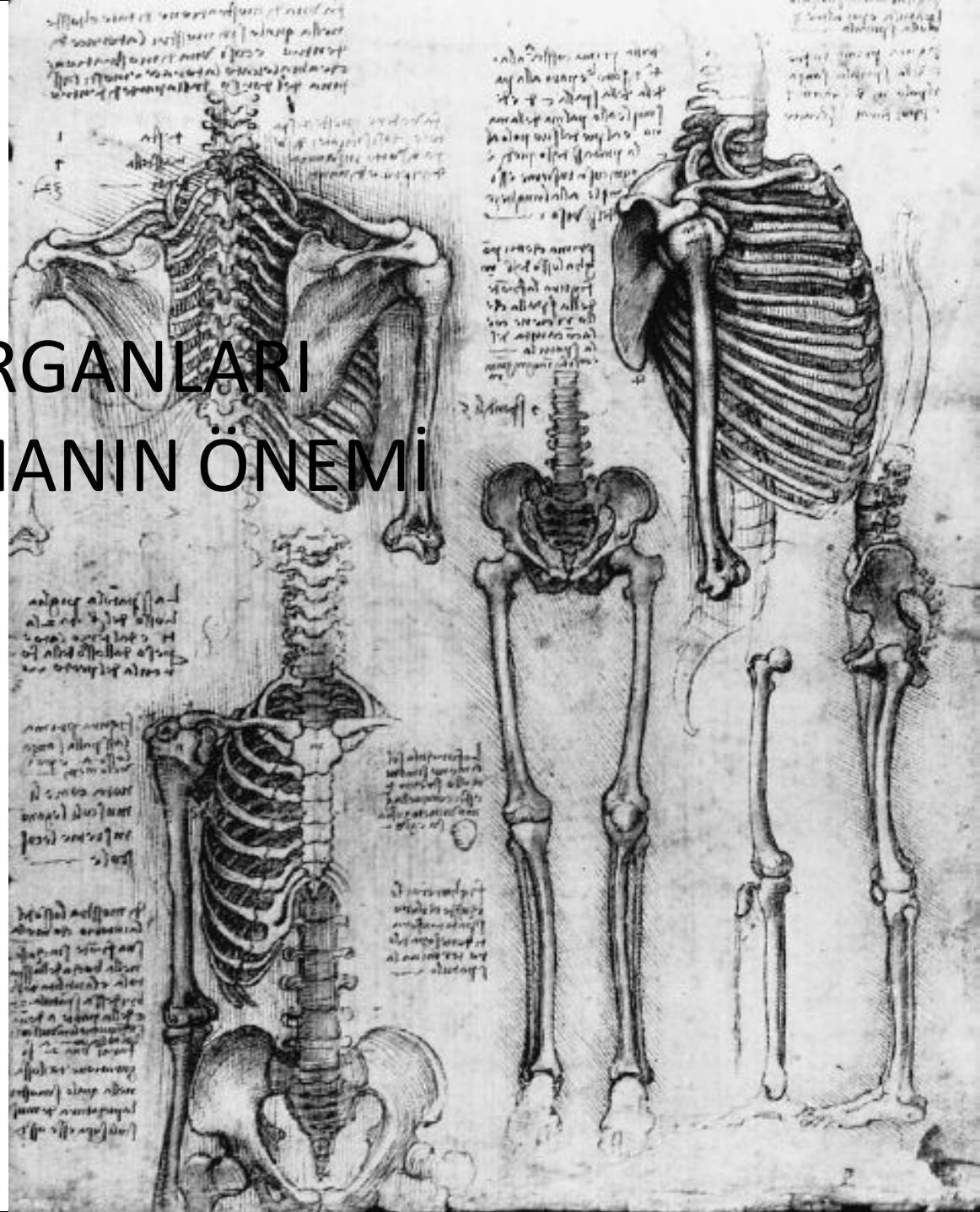

BAŞ-BOYUN ANATOMİSİ

A13863
11361
Series 8
boluslu 12/11/13

☒ boluslu 12/11/13

- ☒ Registered Images
 - ☒ boluslu 12/11/13
 - ☒ BEYIN
 - ☒ BEYIN SAPI
 - ☒ BODY
 - ☒ BRAKIEL PLEKSUS
 - ☒ CTV50
 - ☒ CouchInterior
 - ☒ CouchSurface
 - ☒ GTV70
 - ☒ HIPOFIZ
 - ☒ KIAZMA
 - ☒ LARENKS
 - ☒ MANDIBULA
 - ☒ MEDULLA
 - ☒ ORAL KAVITE
 - ☒ OZEFGUS
 - ☒ PTV
 - ☒ SAG COCHLEA
 - ☒ SAG GOZ
 - ☒ SAG LENS
 - ☒ SAG OPTIK SINIR
 - ☒ SAG PAROTIS
 - ☒ SAG TEMPORAL
 - ☒ SOL COCHLEA
 - ☒ SOL GOZ
 - ☒ SOL LENS
 - ☒ SOL OPTIK SINIR
 - ☒ SOL PAROTIS
 - ☒ SOL TEMPORAL
 - ☒ TIROID
 - ☒ YUTAK KASLARI
- ☒ Reference Points
- ☒ User Origin

Selection Registration Contouring Fields

Ready

start

KAR



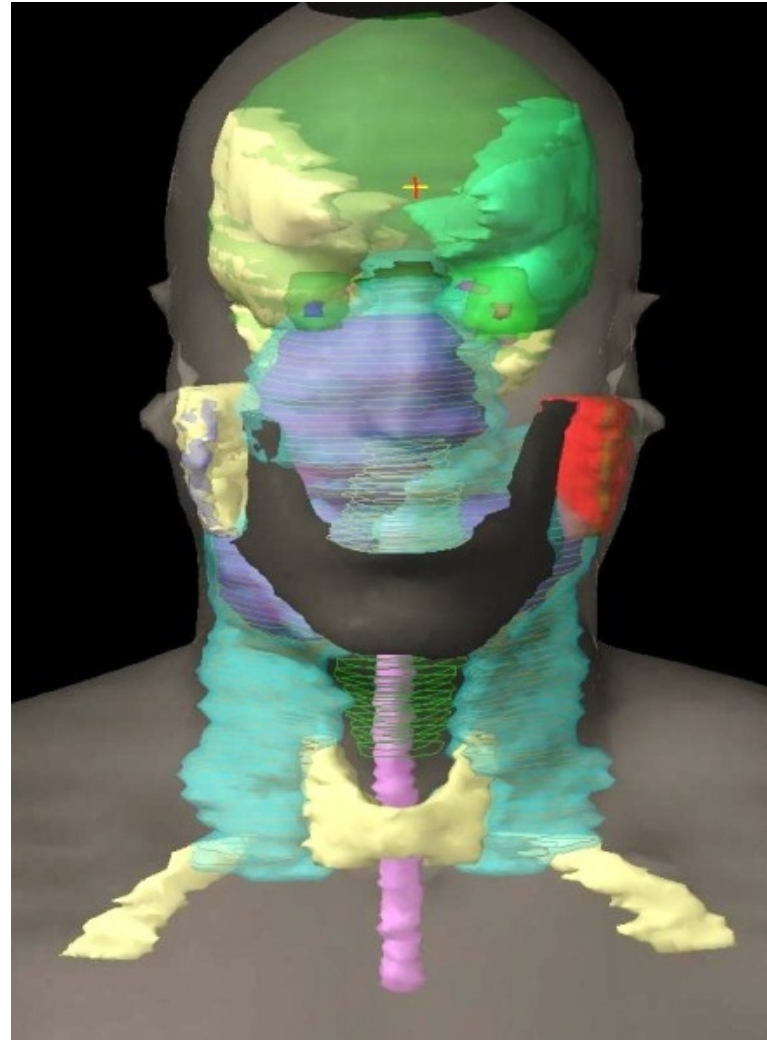

BÖLGELER

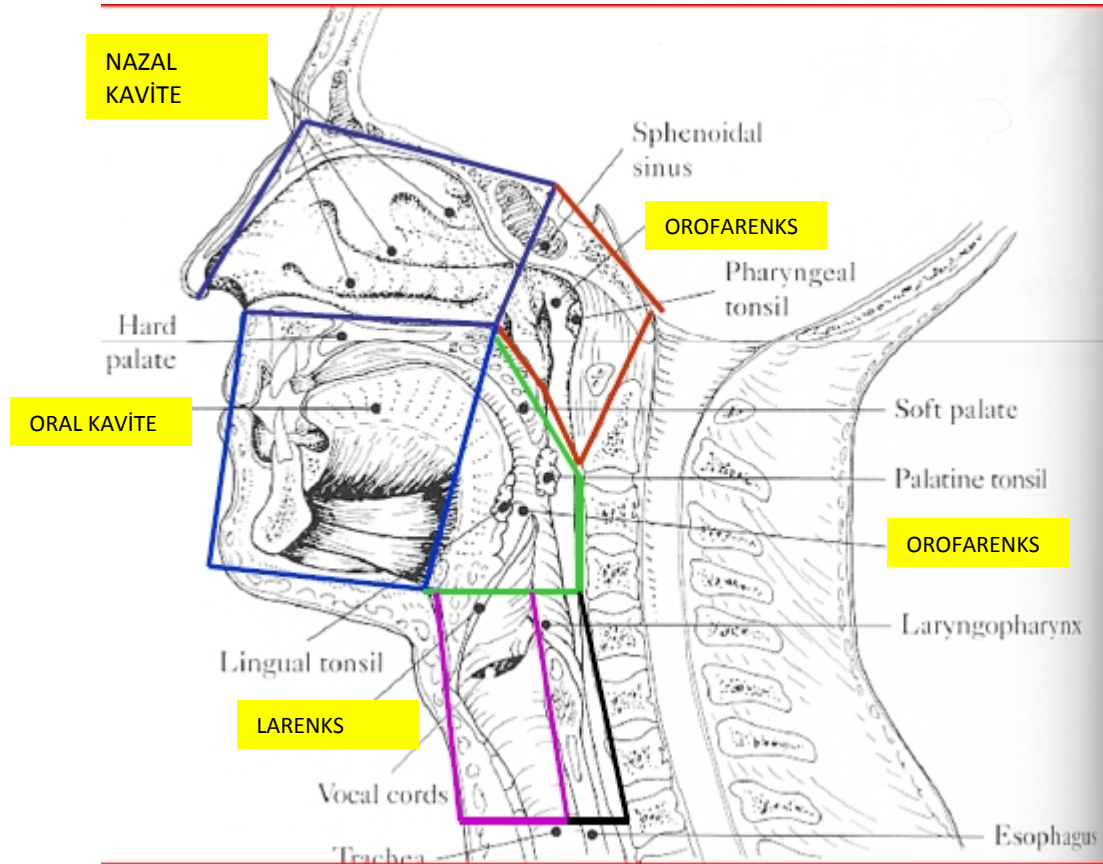

KRİTİK ORGANLAR-OAR



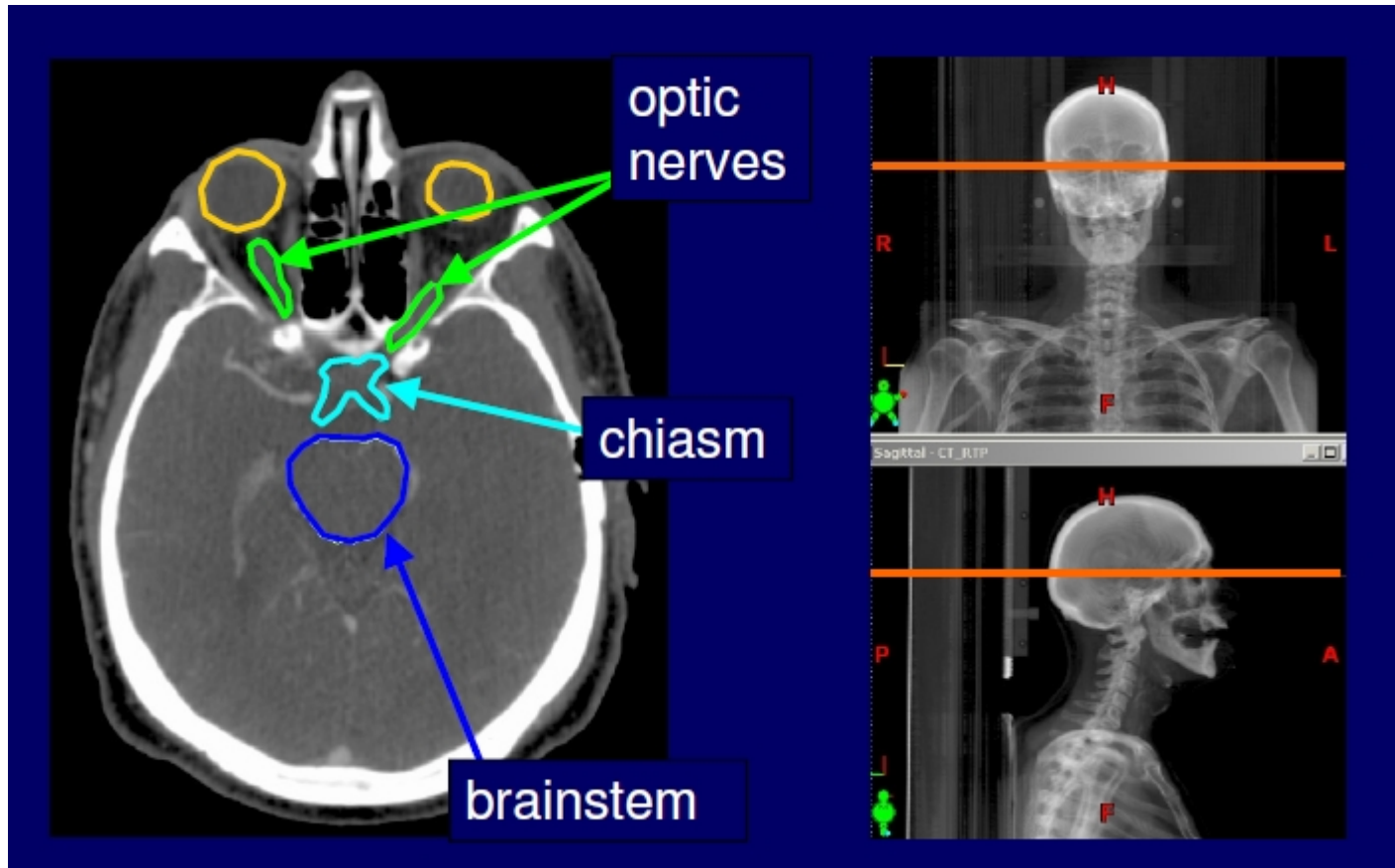

OPTİK SİNİR ve KİAZMA

KRİTİK ORGANLAR-OAR

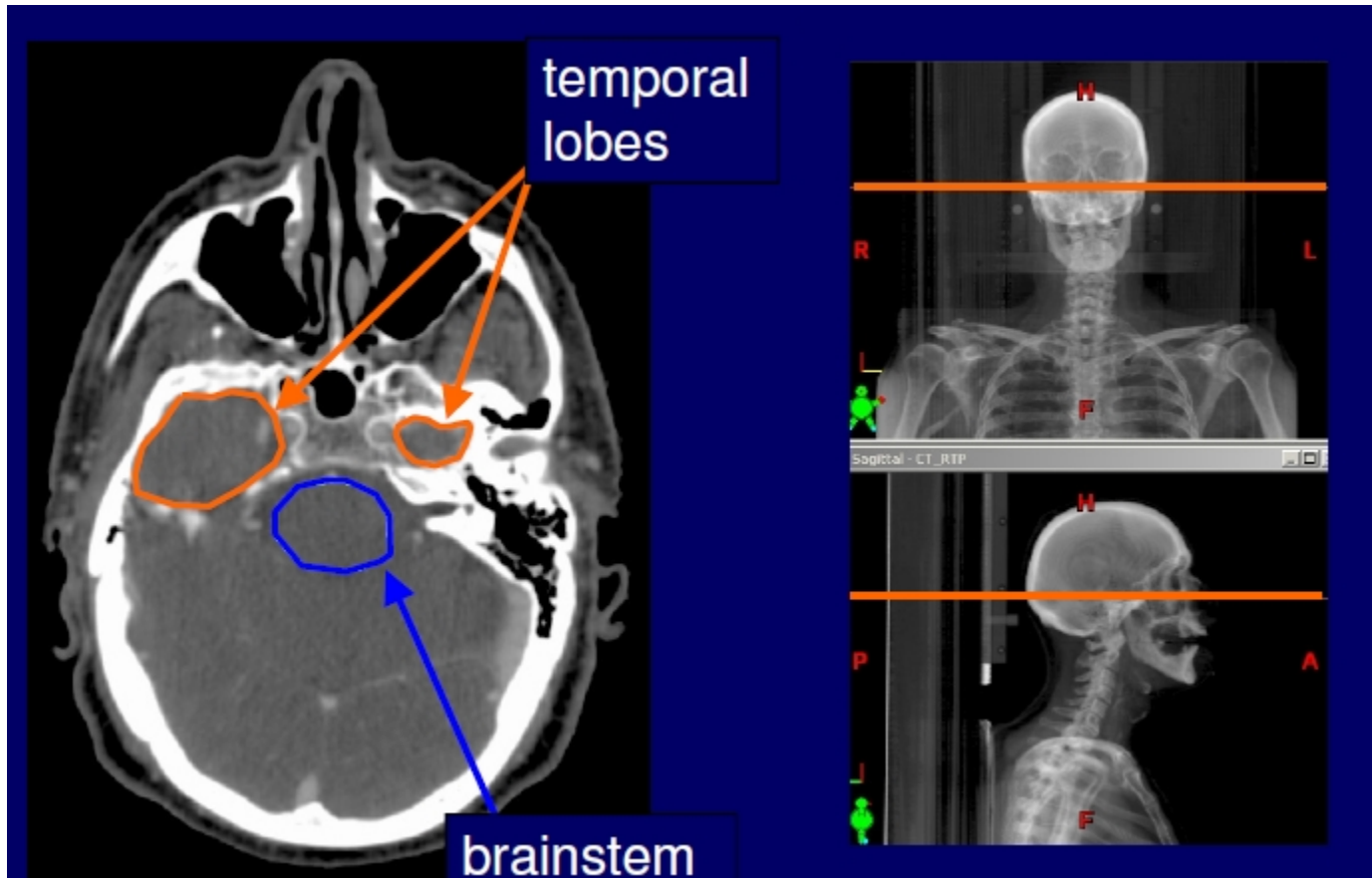

TEMPORAL LOB

KRİTİK ORGANLAR-OAR

Temporal lobe

Four different parts: superior, lateral, inferior and medial.

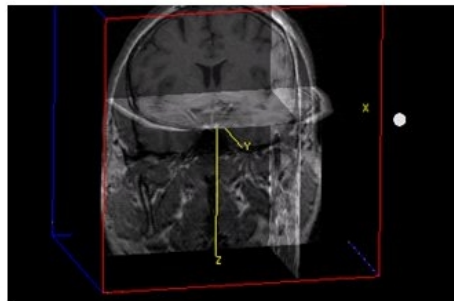

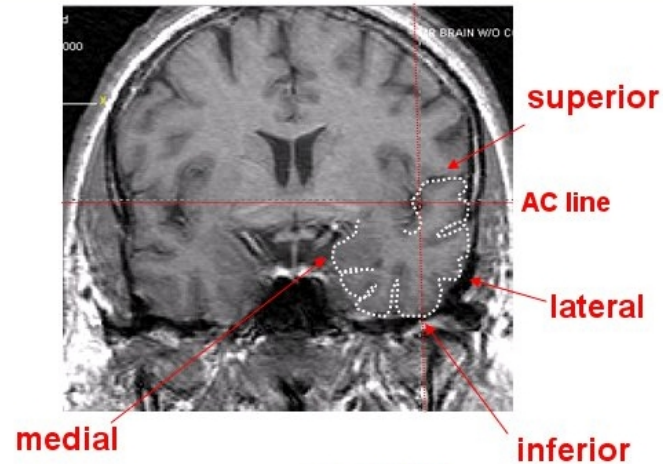

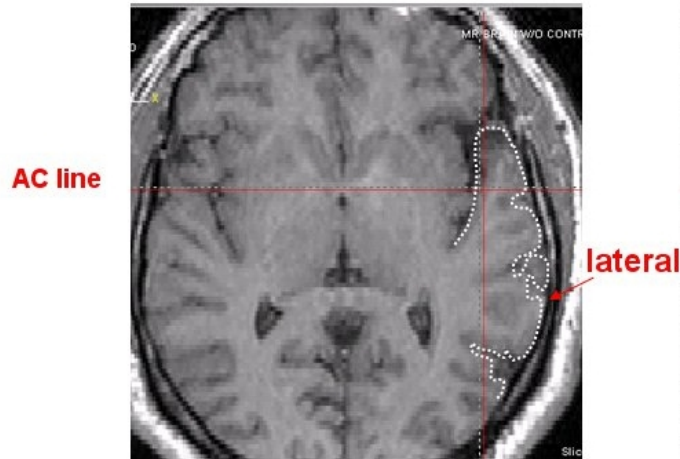

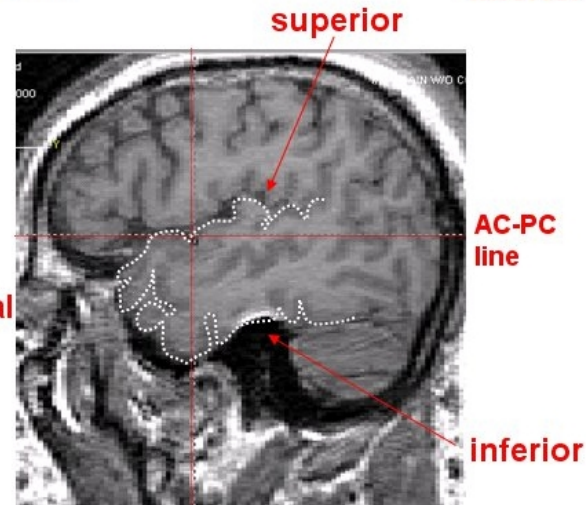

KRİTİK ORGANLAR-OAR



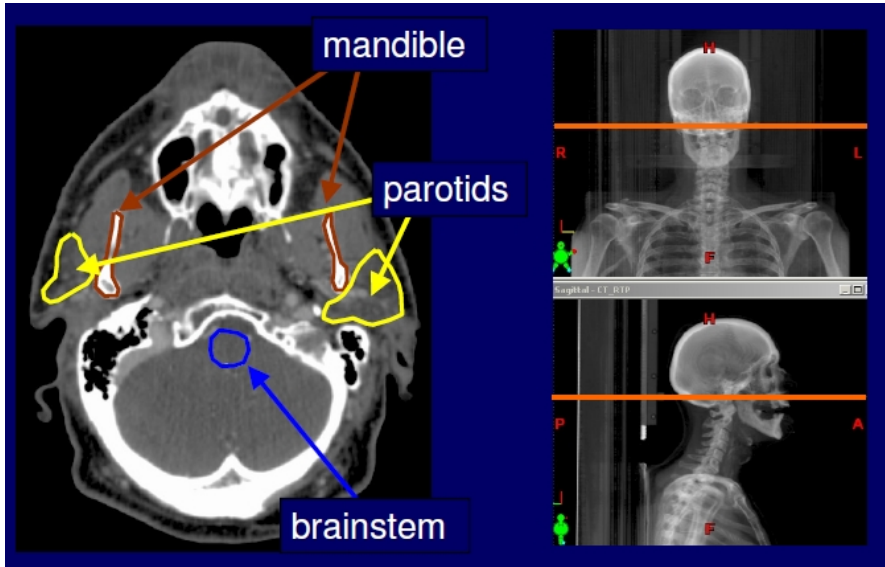

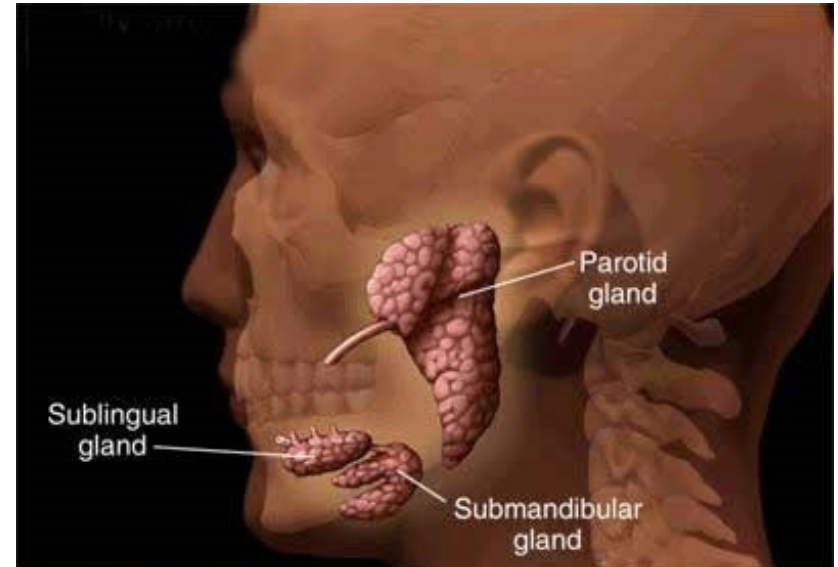

PAROTİS, SUBMANDİBULAR, BEYİN SAPI

KRİTİK ORGANLAR-OAR

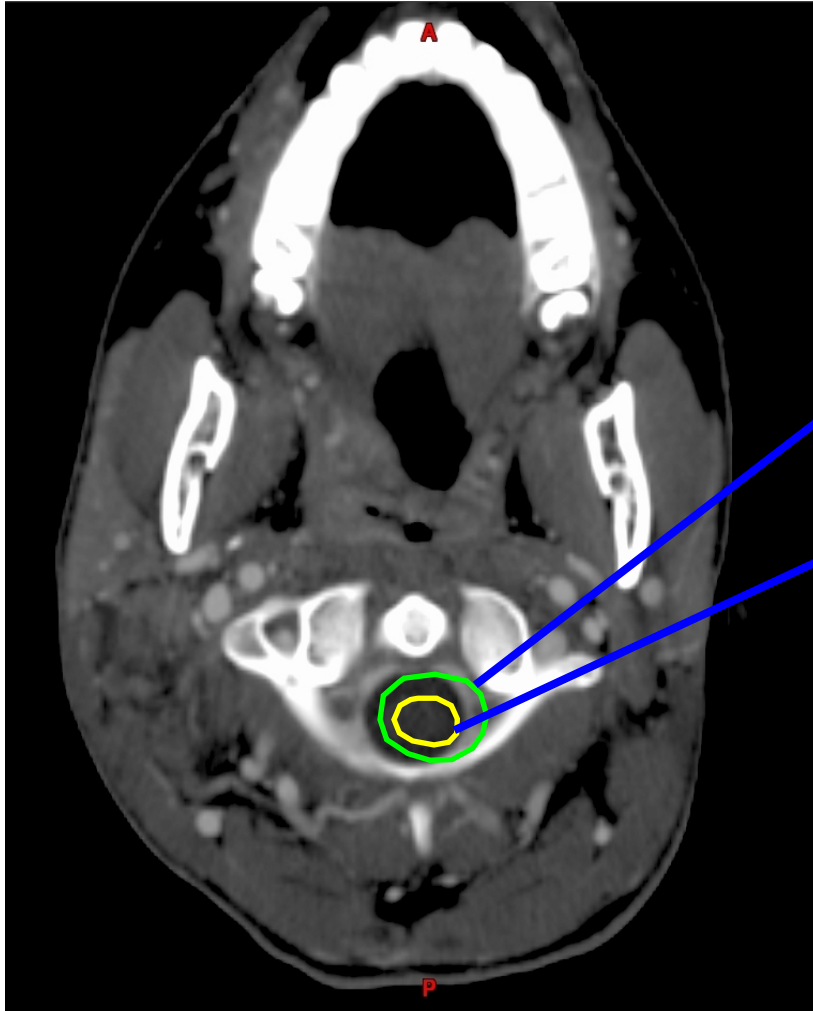

Spinal kanal

ve

Spinal kord

KRİTİK ORGANLAR-OAR



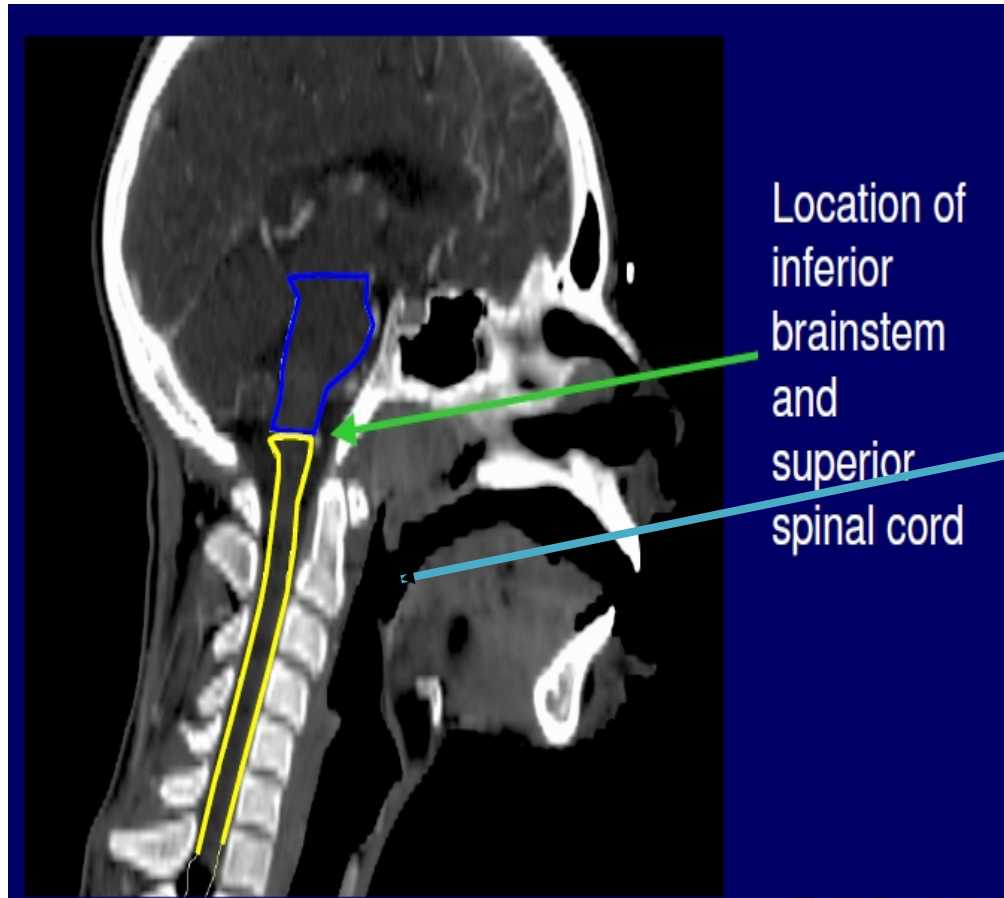

BEYİN SAPI

MEDULLA

BEYİN SAPI ve MEDULLA

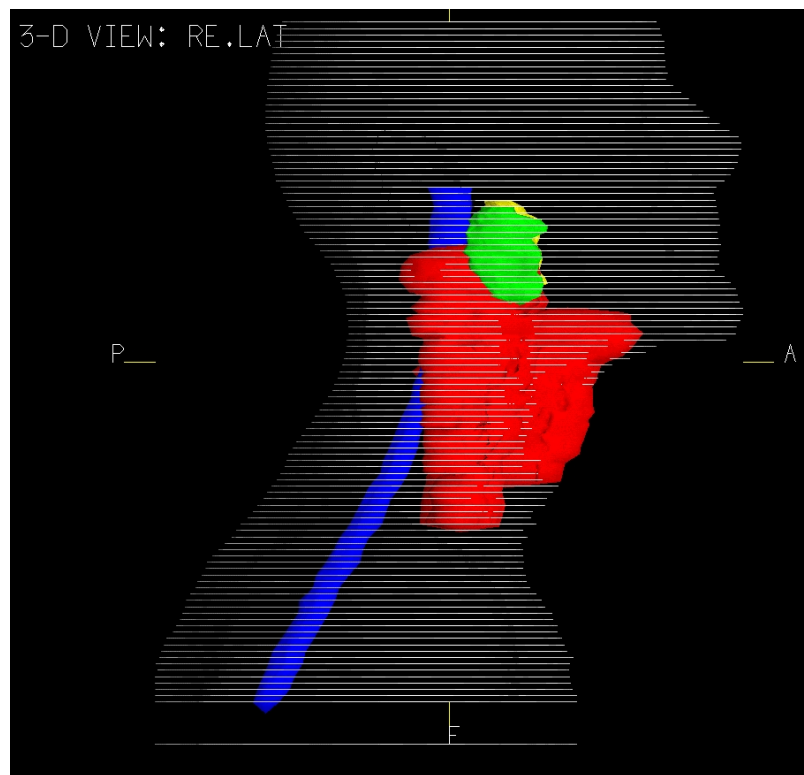

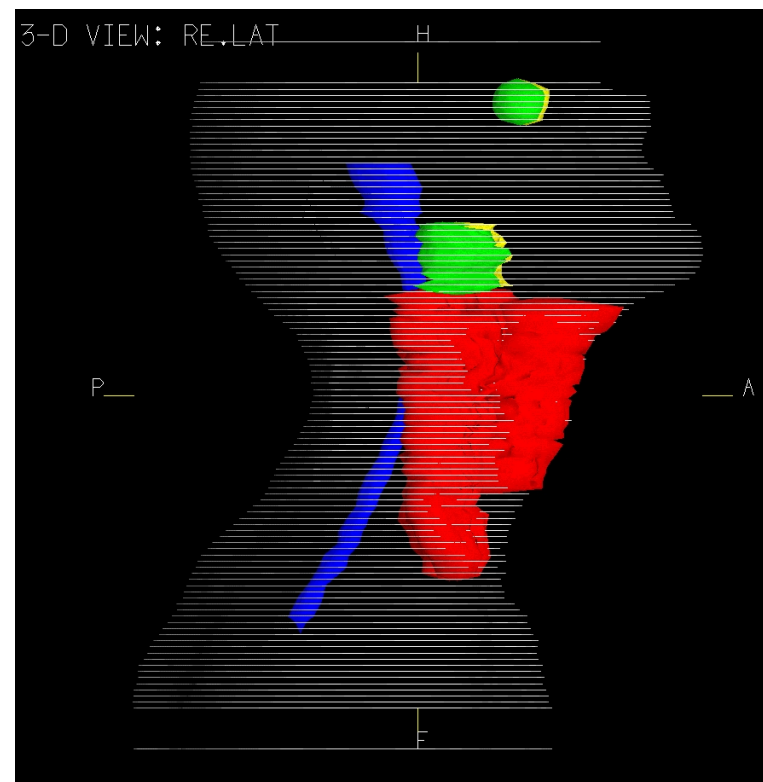

Kompleks Anatomik Bölge

- Optik sinirler, kiazma, gözler, lensler
- Spinal kord, beyinsapı
- Parotis
- Ağız boşluğu
- Temporal loblar
- Mandibula
- Larinks ...

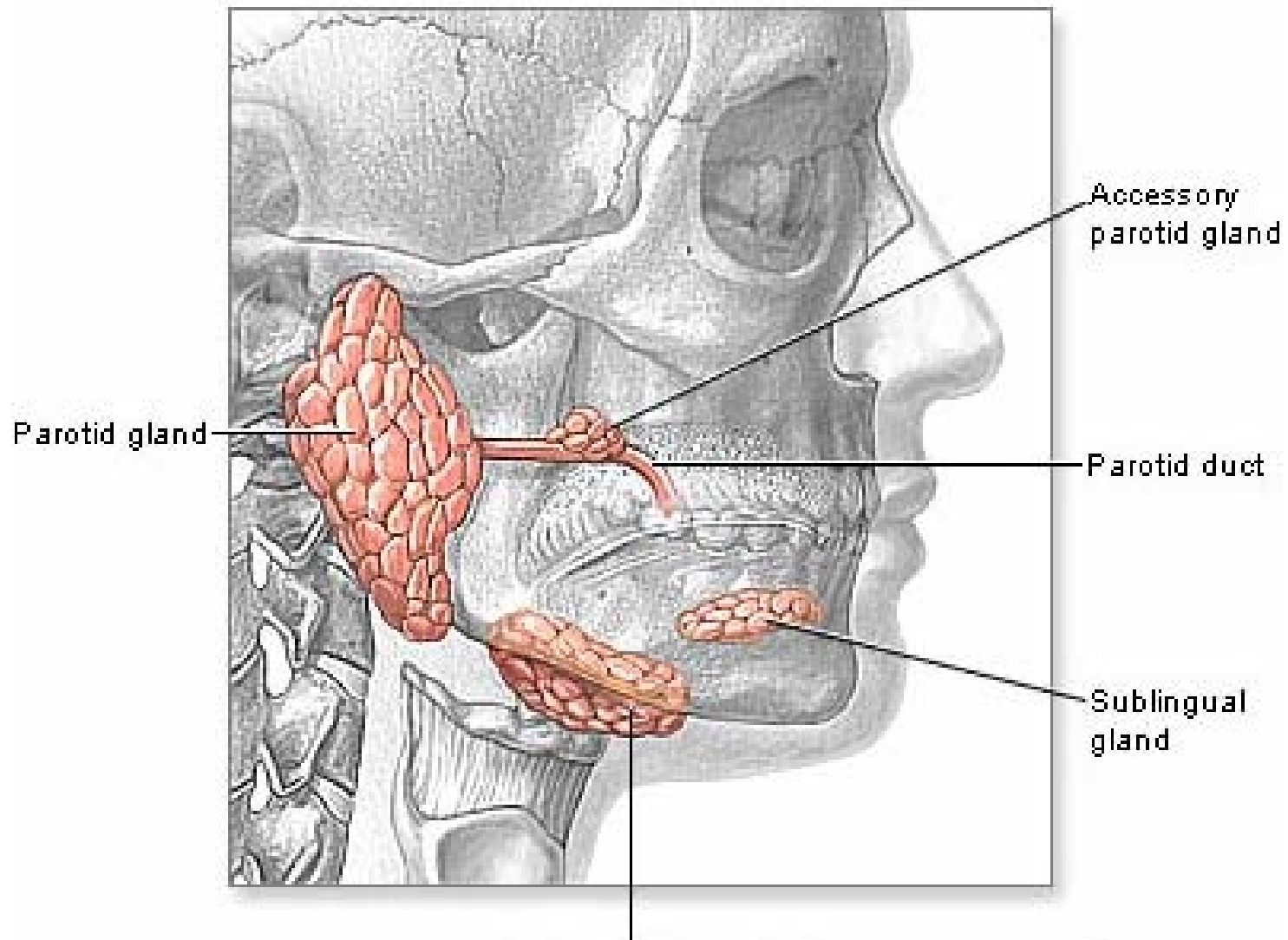

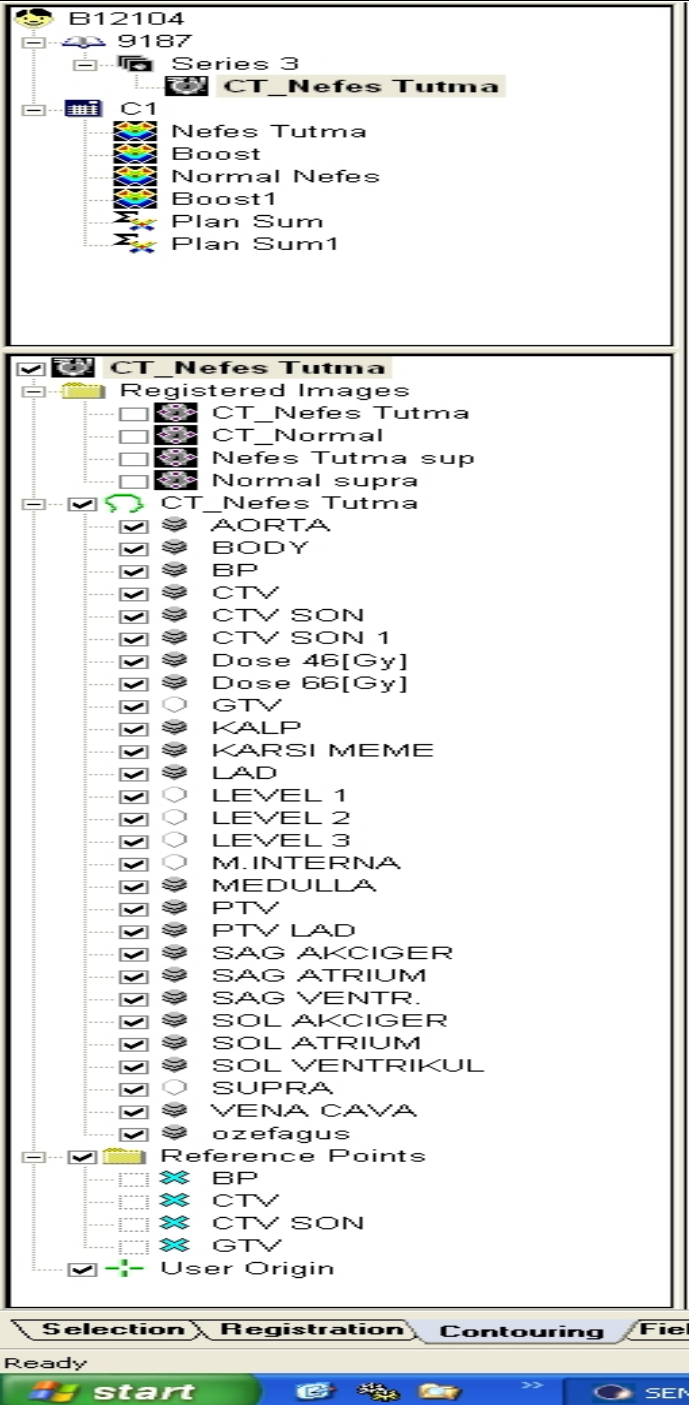

MEME



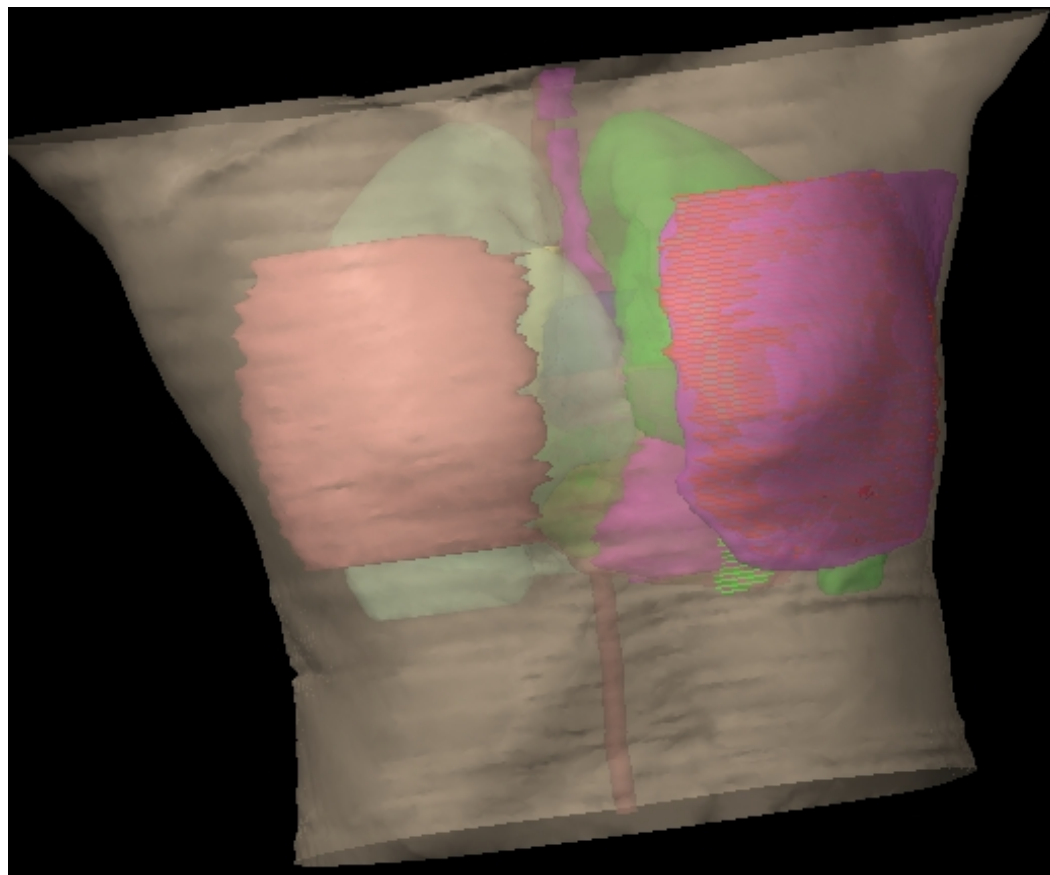

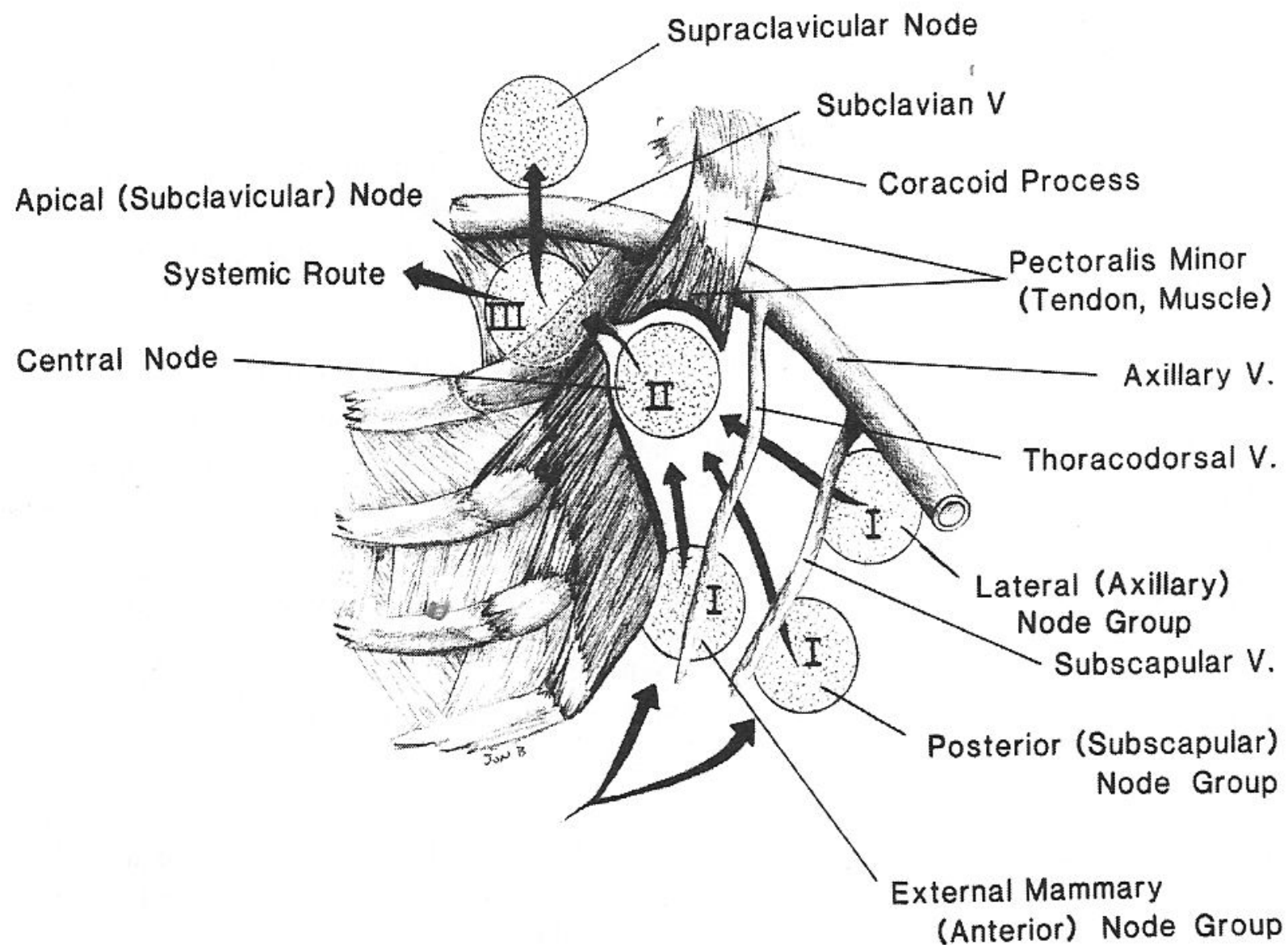

AKCIĞER



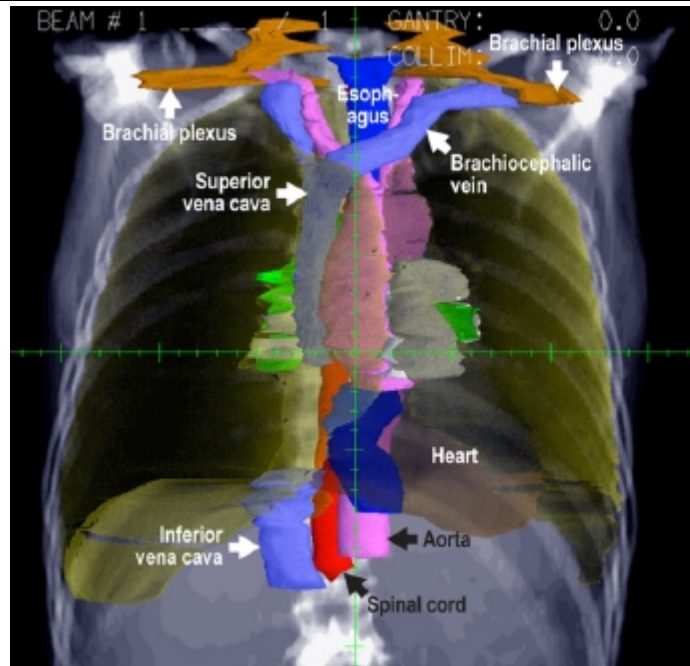

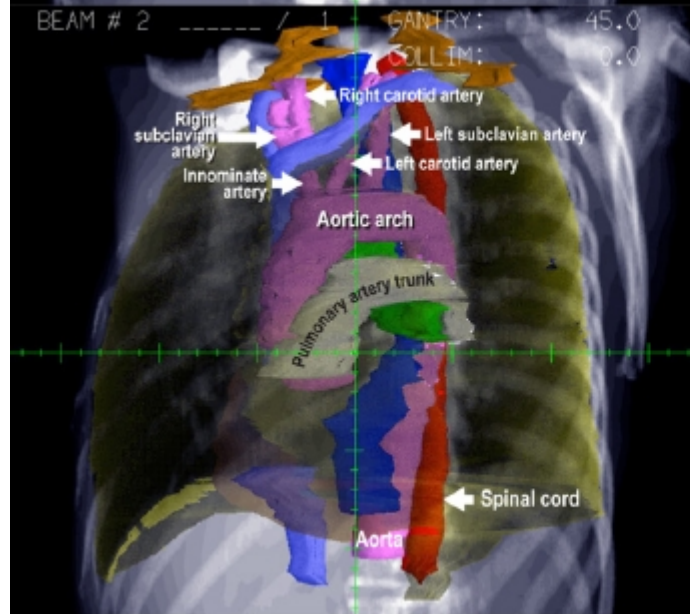

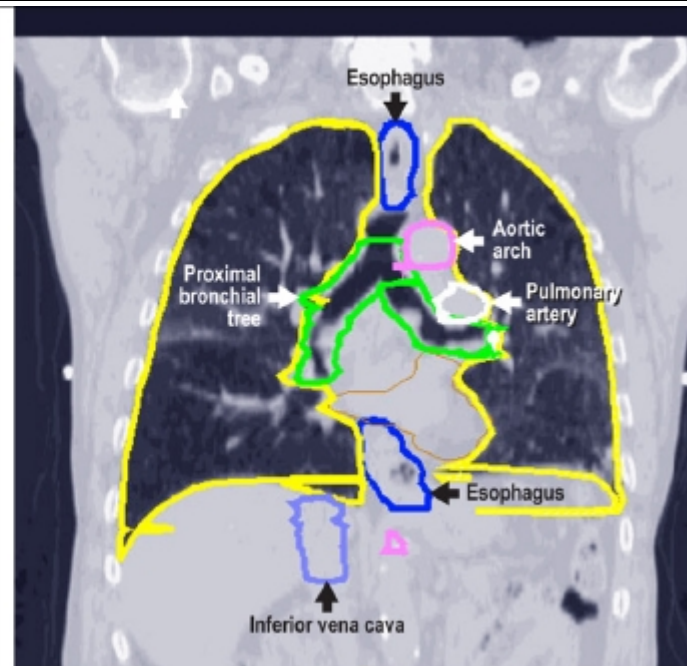

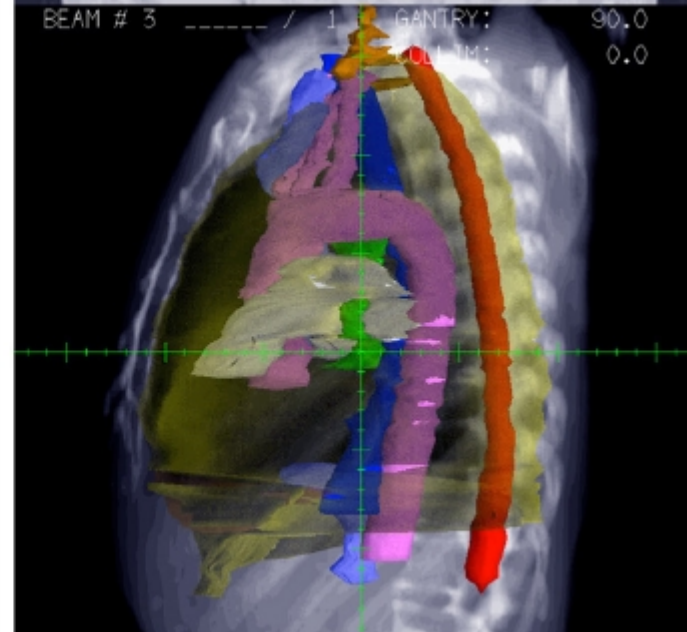

PELVİS BÖLGESİ





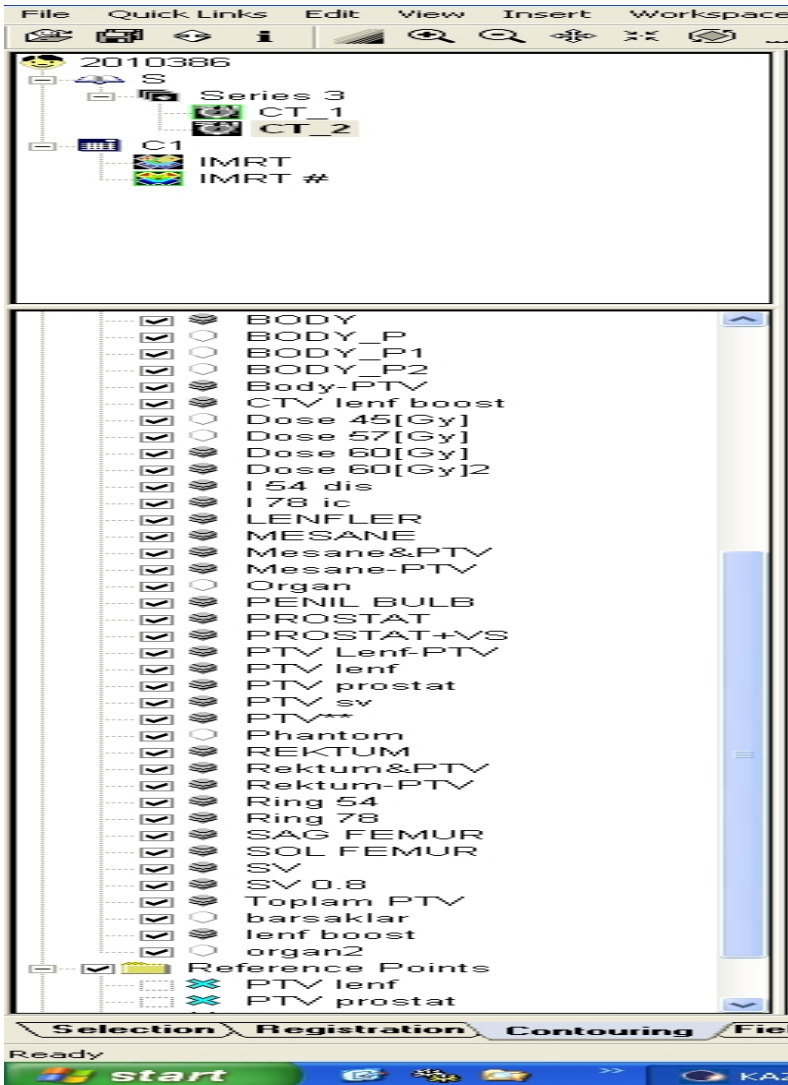

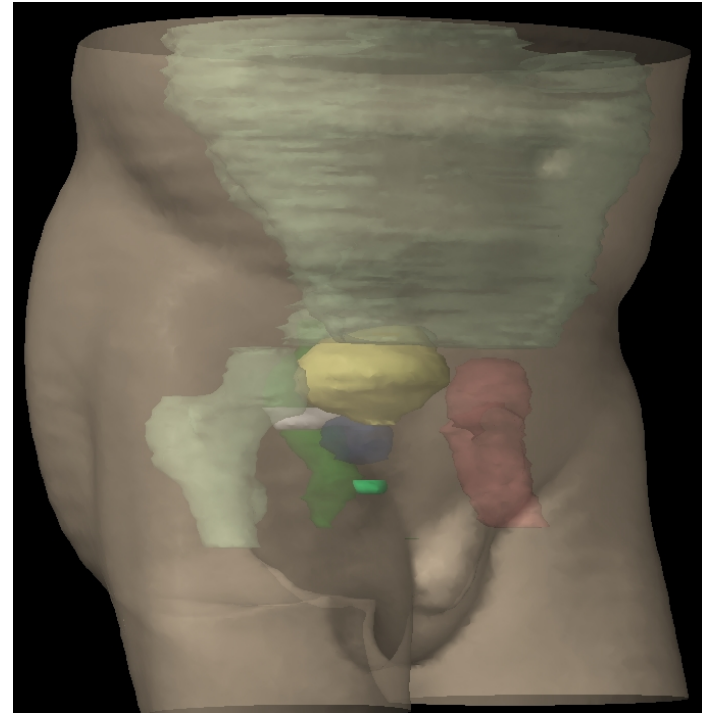

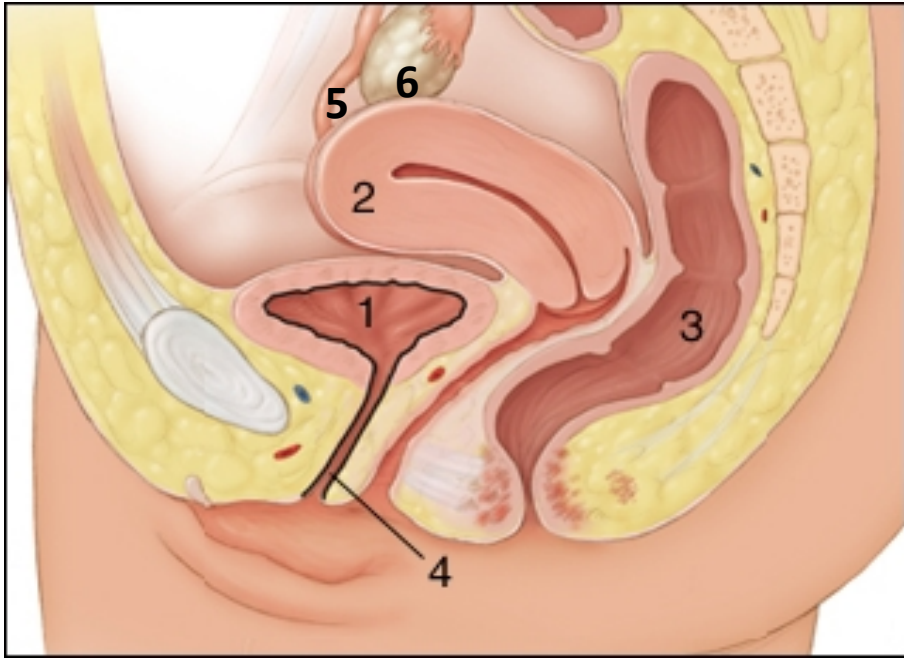

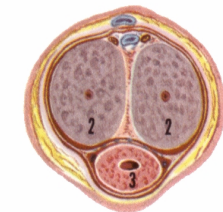

SECTION THROUGH PENIS



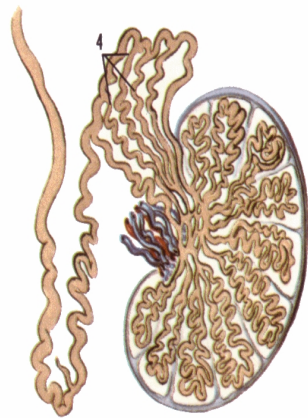

SCHEME OF DUCT ARRANGEMENT IN THE TESTIS AND EPIDIDYMIS

- 1. UB
- 2. Uterus
- 3. Rectum
- 4. F tube
- 5. ovary

MALE PELVIC ORGANS



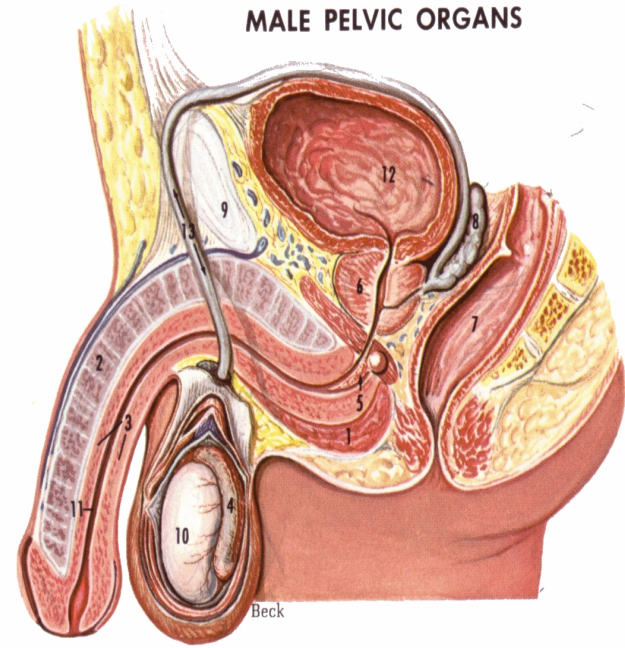

- | | |
|--------------------------------|---------------------|
| 1. Bulb of urethra | 7. Rectum |
| 2. Corpus cavernosum | 8. Seminal vesicle |
| 3. Corpus spongiosum | 9. Symphysis pubis |
| 4. Epididymis | 10. Testis |
| 5. Duct of bulbourethral gland | 11. Urethra |
| 6. Prostate gland | 12. Urinary bladder |
| | 13. Ductus deferens |



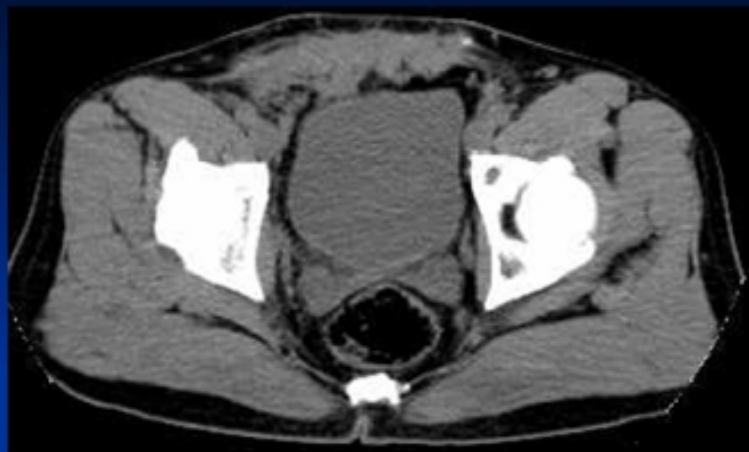

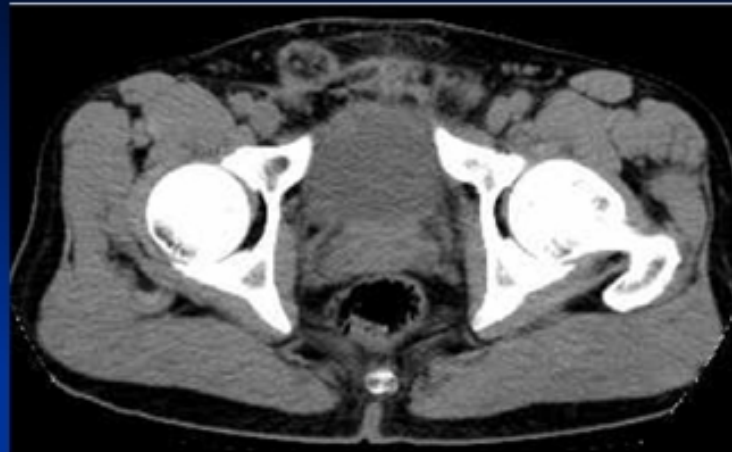

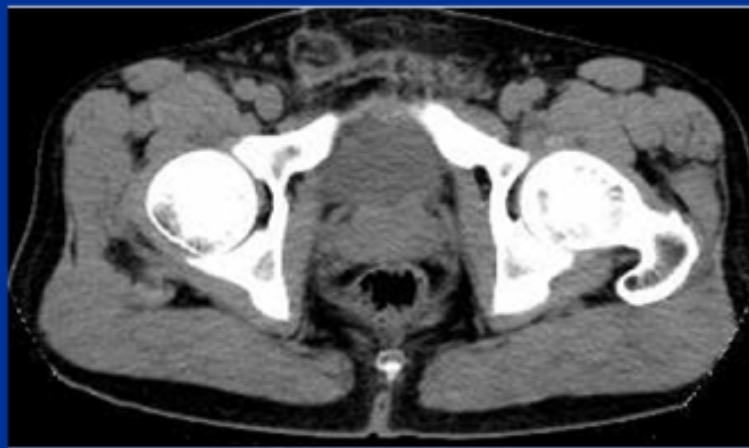

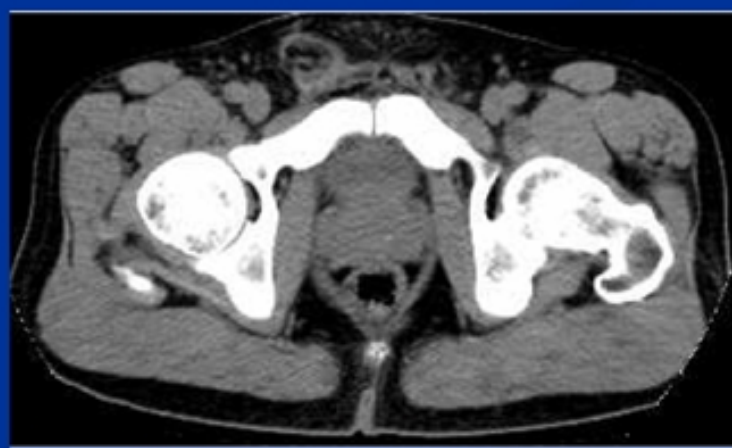

Kontrastlı T1 aksiyel (Flash)



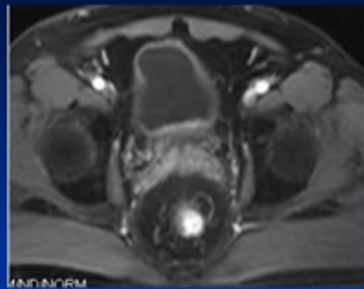

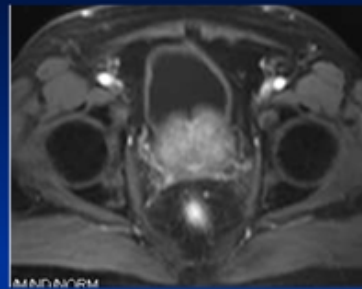

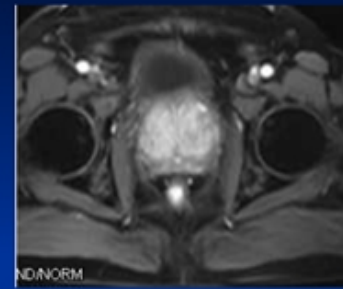

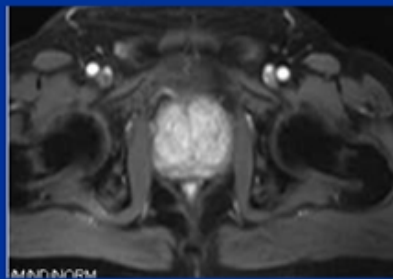

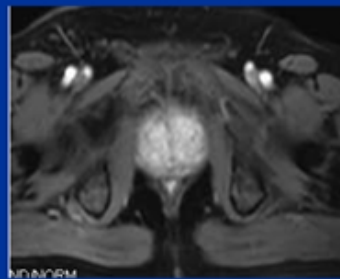

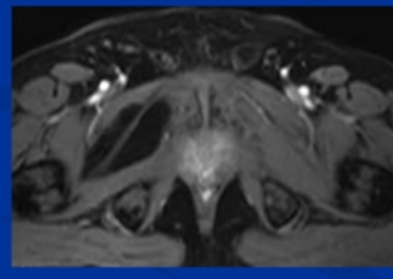

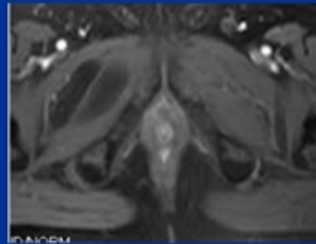

Kontrastlı T1 sagittal (Flash)



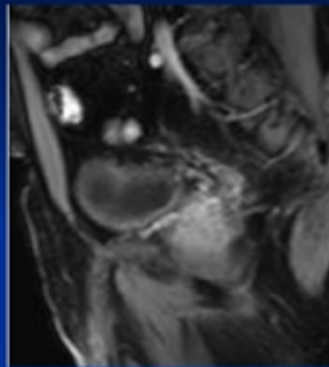

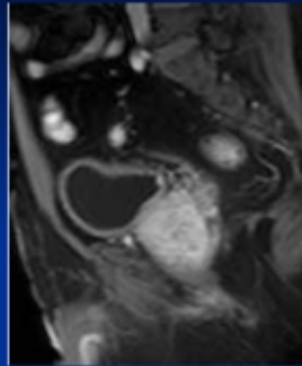

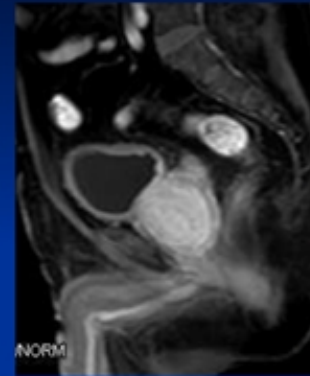

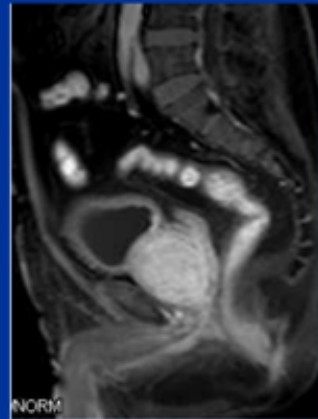

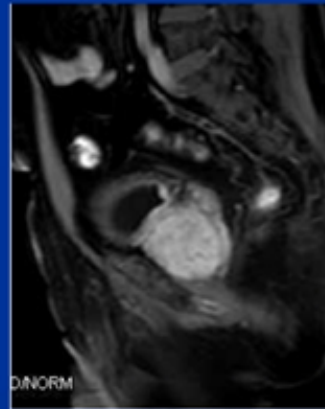

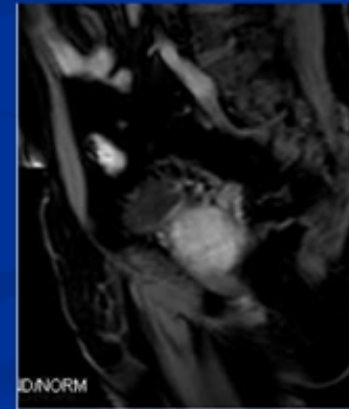

Kontrastlı T1 koronal (Flash)

